Review Article

A Complete Examination on Scrub Typhus

Senthil Pandi Kanagaraj*, Naveena Baburaj, Vimalesh Mani

Department of Pharmacy Practice, Arulmigu Kalasalingam College of Pharmacy, Krishnan Koil, Tamil Nadu – 626 126, India. *Corresponding author's E-mail: senthilpandi64@gmail.com

Received: 14-05-2023; Revised: 20-07-2023; Accepted: 26-07-2023; Published on: 15-08-2023.

ABSTRACT

Scrub typhus first defined in Japan in 1899, is an acute infectious disorder of variable severity this is transmitted to people through an arthropod vector of the Trombiculidae family (*Orientia tsutsugamushi*) infection is transmitted via the chew of larval trombiculid mites. The pathophysiological hallmark of scrub typhus is disseminated vasculitis with next vascular injury that entails organs inclusive of skin, liver, brain, kidney, meninges and the lung. The organism multiplies at the web site of inoculation that progresses directly to necrosis and evolves into an eschar with regional lymphadenopathy. Techniques encompass detection of antibodies to O. Tsutsugamushi by means of immunofluorescence assay (IFA), enzyme-related immunosorbent assay (ELISA), and fast diagnostic assays. Tetracycline, azithromycin, doxycycline, and rifampicin are effective antimicrobials for scrub typhus. Several studies shows that particularly doxycycline and Azithromycin have broadly used for the treatment of scrub typhus.

Keywords: Scrub typhus, ELISA, IFA, Tetracycline.

INTRODUCTION

Scrub typhus first defined in Japan in 1899, is an acute infectious disorder of variable severity this is transmitted to people through an arthropod vector of the Trombiculidae family¹ (*Orientia tsutsugamushi*) infection is transmitted via the chew of larval trombiculid mites². It causes a disseminated vasculitic and perivascular inflammatory lesions ensuing in sizeable vascular leakage and give up-organ injury³. The typhus and 'noticed' fever are due to microorganism of the own family Rickettsiaceae, which can be obligate intracellular, Gram terrible, non-flagellate small pleomorphic coccobacilli. The species of the genus Rickettsia are divided in to:

Typhus institution: inflicting classical epidemic typhus.

Spotted fever organization: causing Rocky Mountain noticed fever.

Scrub typhus: caused by Orientia tsutsugamushi.

The genus formerly named Rochalimaea has been categorized inside the own family Bartonellaceae which causes trench fever. Coxiella burnetti causes Q fever and tribe Ehrlichia can motive fever in human and several equine and dog species.

'Typhus' has been derived from Greek phrase 'Typos' for 'fever with stupor' or smoke cognate with the Sanskrit word for 'smoke', dhupa'.⁴

Scrub typhus is an acute febrile infection characterised by way of an average eschar, generalized lymphadenopathy, skin rashes, and indistinct non-precise signs and symptoms together with myalgia, headache, and cough.⁵

Pathogenesis

The pathophysiological hallmark of scrub typhus is disseminated vasculitis with next vascular injury that

entails organs inclusive of skin, liver, brain, kidney, meninges and the lung. The organism multiplies at the web site of inoculation that progresses directly to necrosis and evolves into an eschar with regional lymphadenopathy. Within a few days, sufferers develop rickettsemia with contamination of the vascular endothelium resulting in vascular injury in several organs. The injury reasons disseminated intravascular coagulation (DIC) with platelet intake, vascular leak, pulmonary edema, surprise, hepatic disorder and meningoencephalitis.⁶

Diagnosis

Laboratory exams grow to be obligatory for affirmation of the diagnosis. Techniques available encompass direct methods like isolation of the pathogen in cellular cultures (HeLa, L929, Vero, and BHK21) and detection of scrub typhus-unique DNA like 56 kDa, forty seven kDa, 16S ribosomal RNA, and GroEL gene targets via polymerase chain reaction (PCR). Oblique techniques encompass detection of antibodies to O. Tsutsugamushi by means of immunofluorescence assay (IFA), enzyme-related immunosorbent assay (ELISA), and fast diagnostic assays⁸.

The maximum not unusual approach hired for prognosis of scrub typhus is serology. It is widely known that demonstration of \geq four-fold rise in titers of antibody in paired sera is required for analysis. However, for steering of preliminary treatment, there's a want for speedy prognosis at the time of admission.⁹

ST detect across IgM ELISA: IgM antibodies to wash typhus had been detected in serum the use of the Scrub Typhus IgM ELISA system 10. ELISA is a relatively less expensive and less complicated take a look at to carry out without requirement of luxurious fluorescent microscopes.⁹



142

©Copyright protected. Unauthorised republication, reproduction, distribution, dissemination and copying of this document in whole or in part is strictly prohibited.

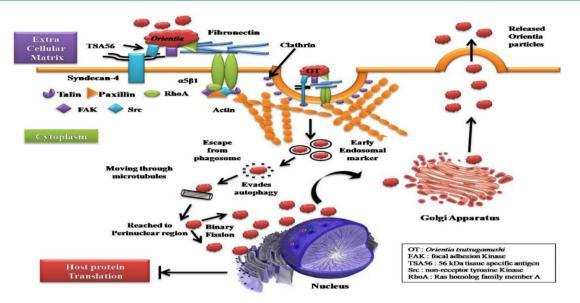

Figure 1: Hypothetical version by said activities for the replicative cycle of Orientia tsutsugamushi in nonphagocytic cells⁷

These ELISA plates with 96 wells had been lined with ten recombinant antigens of O. Tsutsugamushi, targeting antibodies to the fifty six-kDa antigen. The test become achieved according with system outlined by way of the kit producers. In short, after absorption with Rheumatoid factor (RF) sorbent, serum samples and controls were diluted 1:100 with diluent. After incubation and washing of ELISA plates, OD (Optical Density) readings have been taken at 450nm in iMark Microplate Reader (Bio-Rad, Japan). Cut-off values were calculated and interpretation of the take a look at effects become computed as said in advance.¹¹

INBIOS SCRUB TYPHUS detect IGM rapid test

The check changed into completed according with the technical brochure provided within the kit. Briefly, threeµl of serum samples have been delivered to the strip, followed by the addition of three drops of Chase buffer provided inside the kit. Outcomes have been read within 15-20 mins. A single crimson line appears at the control place and if the affected person has ST antibody, a 2nd purple line seems at the check region. ¹¹

IFA

The IFA assay was used because the reference standard for the analysis of scrub typhus. This became carried out on paired (acute and convalescent) sera at Siriraj hospital using set up method.10 In brief, pooled antigens of O. Tsutsugamushi strain Karp, Kato and Gilliam have been noticed on a glass slide kindly supplied via the countrywide research Institute of fitness (NIH), Ministry of Public health, Thailand. Initial screening become accomplished using a dilution of 1:50, after which positives had been assayed the usage of 2-fold serial dilutions from 1:100 to 1:6,400. Antibody binding became determined the use of a fluorescent microscope (Olympus BX50, Olympus organisation, Tokyo, Japan). Recognized high-quality and bad manage sera were run with each test. A advantageous result for scrub typhus contamination turned into defined as a unmarried IFA IgM titer towards O. Tsutsugamushi of 1:400 or a 4-fold or greater rise in IFA IgM titer,11 and/or a single IgG titer 1:800 or a 4-fold or more rise in IgG titer. ¹²

Signs and Symptoms

The incubation duration for symptoms is among six and twenty-one days from publicity. The medical picture is characterised by using unexpected onset fever with chills, headache, backache and myalgia, profuse sweating, vomiting and enlarged lymph nodes. ¹³ In some sufferers, an eschar may additionally expand on the web site of chigger feeding, usually at sites where the skin surfaces meet, consisting of axilla, groin and inguinal areas. ¹⁴

5 to eight days after the onset of fever, a macular or maculopapular rash may additionally seem at the trunk and later amplify to the palms and the legs in a small share of sufferers.¹⁴ Headaches of scrub typhus contamination include pneumonia, acute respiratory misery syndrome (ARDS) like photo, myocarditis, encephaliti, hepatitis, DIC, hemophagocytic syndrome¹⁵, acute kidney injury, acute pancreatitis, transient adrenal insufficiency, subacute painful thyroiditis and presentation as an acute abdomen¹⁶.

Several neurological manifestations have been observed in the setting of scrub typhus infection. The maximum common neurological presentation in scrub typhus is as meningitis, meningoencephalitis or encephalitis.¹⁷ Others include cerebral venous thrombosis, Guillain-Barre Syndrome, brief Parkinsonism and myoclonus, opsoclonus¹⁸, cerebellitis, transverse myelitis, polyneuropathy, facial palsy, abducens nerve palsy and bilateral optic neuritis.¹⁹

Treatment

Tetracycline, azithromycin, doxycycline, and rifampicin are effective antimicrobials for scrub typhus. Several studies shows that particularly doxycycline and Azithromycin have broadly used for the treatment of scrub typhus.



Doxycycline

It has been the mainstay of remedy for most rickettsial illnesses, which include scrub typhus in much less ill sufferers it became given at a dose of a hundred mg IV or orally two times each day for 7 to 14 days²⁰. In significantly sick sufferers, particularly those in shock, the absorption of enterally administered doxycycline may be intricate. In such conditions, intravenous doxycycline should be used; in which unavailable, intravenous azithromycin can be utilized in isolation or blended with enteral doxycycline^{21,22}.

Azithromycin

It is an incredible opportunity, especially when resistance to doxycycline is suspected²³ Azithromycin is also the encouraged drug for remedy of scrub typhus in pregnancy²⁴ slight infections: 500 mg unmarried dose excessive infections: 500 mg once each day for 3 to five d; 1 g loading dose can be given ¹³.

Rifampicin

It is any other option. However, the danger of inducing resistant tuberculosis must be weighted in undiagnosed patients, and for this reason clinicians need to not regard this agent as a first-line treatment alternative however should bear in mind it as a 2d-line remedy alternative after exclusion of active tuberculosis.600 to 900 mg daily for 7 dln one trial of patients with moderate scrub typhus, Rifampicin became found to have shorter defervescence time while in comparison with doxycycline²⁵.

Differential Diagnosis

Scrub typhus is one of the maximum underdiagnosed causes of tropical fevers. It is able to present as a fever of unknown foundation and as with different rickettsioses can purpose diagnostic confusion. Scrub typhus offering with encephalitis may be tough to distinguish from different commonplace reasons of viral or bacterial encephalitis. It is able to now and again present without eschar with only flulike signs and symptoms, accordingly may be confused with different reasons of acute febrile illness. Despite the fact that the incidence of eschar in acute scrub typhus can range from 10% to ninety%, these may be without difficulty disregarded.

Seeing that it is able to have an effect on nearly each organ gadget in the body, despite a high index of medical suspicion and the fine clinical information, diagnosis remains hard, and the well timed initiation of suitable remedy is sometimes behind schedule.

The subsequent illnesses have to be kept in differentials:

Malaria, Dengue, Leptospirosis, Typhoid fever (eight).

REFERENCES

- 1. Chakraborty S, Sarma N. Scrub typhus: an emerging threat. Indian Journal of Dermatology. 2017 Sep 1;62(5):478.
- Koh GC, Maude RJ, Paris DH, Newton PN, Blacksell SD. Diagnosis of scrub typhus. The American journal of tropical medicine and hygiene. 2010 Mar;82(3):368.
- 3. Rapsang AG, Bhattacharyya P. Scrub typhus. Indian journal of anaesthesia. 2013 Mar;57(2):127-32.
- 4. Mahajan SK. Scrub typhus. JAPI. 2005 Nov;53(955):269-74.
- Lee HB, Kwon KS. Risk factors leading to fatal outcome in scrub typhus patients. Am J Trop Med Hyg. Am. J. Trop. Med. Hyg. 2009;81(3):484-8.
- 6. Peter JV, Sudarsan TI, Prakash JA, Varghese GM. Severe scrub typhus infection: Clinical features, diagnostic challenges and management. World journal of critical care medicine. 2015 Aug 8;4(3):244-9.
- Kala D, Gupta S, Nagraik R, Verma V, Thakur A, Kaushal A. Diagnosis of scrub typhus: recent advancements and challenges. 3 Biotech. 2020 Sep;10(9):396-402.
- Prakash JA. Scrub typhus: risks, diagnostic issues, and management challenges. Research and Reports in Tropical Medicine. 2017 Aug 7:73-83.
- 9. Gupta N, Chaudhry R, Thakur CK. Determination of cutoff of ELISA and immunofluorescence assay for scrub typhus. Journal of Global Infectious Diseases. 2016 Jul;8(3):97-102.
- Perumalla SK, Paul S, Abhilash KP, Gunasekaran K, Rose W, Mahasampath G, Jude PJ. Eschar and IgM ELISA in the diagnosis of scrub typhus. Indian journal of medical microbiology. 2019 Jan 1;37(1):113-5.
- Anitharaj V, Stephen S, Pradeep J, Park S, Kim SH, Kim YJ, Kim EY, Kim YW. Serological diagnosis of acute scrub typhus in Southern India: Evaluation of InBios scrub typhus detect IgM rapid test and comparison with other serological tests. Journal of Clinical and Diagnostic Research: JCDR. 2016 Nov;10(11):DC07.
- Sonthayanon P, Chierakul W, Wuthiekanun V, Blacksell SD, Pimda K, Suputtamongkol Y, Pukrittayakamee S, White NJ, Day NP, Peacock SJ. Rapid diagnosis of scrub typhus in rural Thailand using polymerase chain reaction. The American journal of tropical medicine and hygiene. 2006 Dec 1;75(6):1099-102.
- 13. Gautam P, Poudyal S. Knowledge regarding scrub typhus among nurses at a teaching hospital in Chitwan. Journal of Chitwan Medical College. 2017 Sep 30;7(3):50-4.
- 14. Hayakawa K, Oki M, Moriya Y, Mizuma A, Ohnuki Y, Yanagi H, Fukuda R, Ozawa H, Takizawa S, Takagi A. A case of scrub typhus with acalculous cholecystitis, aseptic meningitis and mononeuritis multiplex. Journal of medical microbiology. 2012 Feb;61(2):291-4.
- Lin YH, Lin YH, Shi ZY. A case report of scrub typhusassociated hemophagocytic syndrome and a review of literature. Japanese Journal of Infectious Diseases. 2014;67(2):115-7.
- 16. Kim S, Park TS, Baek HS, Jin HY. Subacute painful thyroiditis accompanied by scrub typhus infection. Endocrine. 2013 Oct;44:546-8.



Available online at www.globalresearchonline.net

- Misra UK, Kalita J, Mani VE. Neurological manifestations of scrub typhus. Journal of Neurology, Neurosurgery & Psychiatry. 2015 Jul 1;86(7):761-6.
- D'sa S, Singh S, Sowmya S. Opsoclonus in scrub typhus. Journal of Postgraduate Medicine. 2012 Oct 1;58(4):296-301.
- 19. Cho HJ, Choi JH, Sung SM, Jung DS, Choi KD. Bilateral optic neuritis associated with scrub typhus. European Journal of Neurology. 2013;20(12):50-56.
- O B. Singh, Scrub typhus. Stat pearls. 2022 sept 26 [https://www.statpearls.com/ArticleLibrary/viewarticle/97 831].
- 21. Griffith M, Peter JV, Karthik G, Ramakrishna K, Prakash JA, Kalki RC, Varghese GM, Chrispal A, Pichamuthu K, Iyyadurai R, Abraham OC. Profile of organ dysfunction and predictors of mortality in severe scrub typhus infection requiring intensive care admission. Indian Journal of Critical Care Medicine: Peer-reviewed, Official Publication of Indian Society of Critical Care Medicine. 2014 Aug;18(8):497-502.
- 22. Peter JV, Karthik G, Ramakrishna K, Griffith MF, Prakash JA, Job V, Chacko B, Graham PL. Elevated procalcitonin is

associated with increased mortality in patients with scrub typhus infection needing intensive care admission. Indian Journal of Critical Care Medicine: Peer-reviewed, Official Publication of Indian Society of Critical Care Medicine. 2013 May;17(3):174-9.

- Phimda K, Hoontrakul S, Suttinont C, Chareonwat S, Losuwanaluk K, Chueasuwanchai S, Chierakul W, Suwancharoen D, Silpasakorn S, Saisongkorh W, Peacock SJ, Day NP, Suputtamongkol Y. Doxycycline versus azithromycin for treatment of leptospirosis and scrub typhus. Antimicrobial agents and chemotherapy. 2007 Sep:51(9):3259-63.
- 24. Rajapakse S, Rodrigo C, Fernando SD. Drug treatment of scrub typhus. Tropical doctor. 2011 Jan;41(1):1-4.
- 25. Watt G, Kantipong P, Jongsakul K, Watcharapichat P, Phulsuksombati D, Strickman D. Doxycycline and rifampicin for mild scrub-typhus infections in northern Thailand: a randomised trial. The Lancet. 2000 Sep 23;356(9235):1057-61.

Source of Support: The author(s) received no financial support for the research, authorship, and/or publication of this article.

Conflict of Interest: The author(s) declared no potential conflicts of interest with respect to the research, authorship, and/or publication of this article.

For any questions related to this article, please reach us at: globalresearchonline@rediffmail.com New manuscripts for publication can be submitted at: submit@globalresearchonline.net and submit_ijpsrr@rediffmail.com



Available online at www.globalresearchonline.net ©Copyright protected. Unauthorised republication, reproduction, distribution, dissemination and copying of this document in whole or in part is strictly prohibited.