Review Article



Treatment of Wounds in Diabetic Patients

Seema Singh, Richa Srivastava*

Amity Institute of Pharmacy, Amity University, Lucknow Campus, Lucknow-226028, Uttar Pradesh, India. *Corresponding author's E-mail: rsrivastava1@lko.amity.edu

Received: 01-02-2021; Revised: 16-03-2021; Accepted: 25-03-2021; Published on: 20-04-2021.

ABSTRACT

Our body system is very well programmed to repair and heal the wounds are present on our skin in day to day life. The wound healing process is very well defined in body. The mechanisms of body work too well to set the system rolling to heal and repair our tissues automatically. This review reflects about the wound healing stages and the issues that occur in healing of the diabetic cuts and wounds. The increased glucose levels cause impairment of the healing system, hence causing delayed healing in the devitalized tissues.

Keywords: Impairment, wound, tissue, treatment.

OUICK RESPONSE CODE →

DOI:



DOI link: http://dx.doi.org/10.47583/ijpsrr.2021.v67i02.002

INTRODUCTION

wound may be depicted as an interruption of the physical system of cells on the skin and trouble in its purpose in attaching and caring the underlying tissue and organisms. It is primarily due to accidental cuts, tears, pressure, scratches, high temperature, chemicals or subordinate operating invention or disease (ulcer diabetes)¹. The wound ranges from apparent (disturbing the skin) to fractional width (disturbing both epidermis and portion of dermis) and complete width (including subcutaneous fat and bones) wound². Wound curing is a physical method the repair of the damage muscle to human body. This will restore the integrity of the body and will control the work of injured parts. The primary task is to close the wound or the wound may be closed with subordinate intention, and in together ways the treatment response may occur through a sequence of overlying events, and can be determine by internal and external factors³.

Acute wound heals in a restricted amount of period, no complications are frequently seen. Wounded tissue recovers in a probable manner⁴. These wounds will either surgical or painful⁵.

Chronic wound these are wounds those who are not well within the time period. Those factors distort the stability between the bio-burden of the wound and patient resistant system⁶.

The wound curing method can be regulated by several developmental factors and by the release of cytokines at the wound site. Alteration tissue that inhibits the curing process at a controlled time will only expand tissue and prolonged healing ¹⁶.

The inflammatory stage has elaborated vascular response and it has categorized by blood clotting and hemostasis along with cellular procedures, as well as permeation of leukocytes with various purposes in antimicrobial and cytokine free. That will initiate a proliferative response to repair the wound. Some writers divide it into four parts. The presence of the first stage is important for the hemostasis vascular response. A proliferative phase is formed to protection the wound surface with connected development of granular tissue to seal the wound area. The proliferation or spread of fibroblasts, the disposition of collagen and other extravascular matrix and the develop of new blood vessels also include the formation of granular tissue. Once a new tissue created inside the wound to restore the structural integrity and functional volume of the tissue, the remodeling phase is initiated¹⁷.

Diabetes mellitus is a long-lasting metabolic syndrome due to an absence of deficiency in or resistance to insulin^{7,8}.

Diabetic mellitus has been the most vital public health difficulties due to a high frequency, widespread social and financial significances⁹. Delayed cutaneous lesion curing has become a long-lasting difficulty in diabetic patients manly due to hyperglycemia continued inflammatory phases defected angiogenesis, reduced appearance of cytokines, oxidative stress, vascular deficiency, and bacterial infection, and many other complications related diabetes such as neuropathy, nephropathy, to atherosclerosis, and foot deformity donate to the security of the disease and the growth of long-lasting lesion in patients with diabetes, which is complicated for ulcers, necrosis and elimination^{10,12,13}.



[©]Copyright protected. Unauthorised republication, reproduction, distribution, dissemination and copying of this document in whole or in part is strictly prohibited.

Diabetes mellitus is severe and has become the third major destroyer of persons after cancer and heart disease with the use of some current synthetic drug for effective treatment possibilities¹⁴. Healing impairment of patients with diabetes has still become a important clinical difficulty for surgeons, worldwide due to indistinct etiology¹⁵.

Impaired immunity and wound contamination that may result in exposure or poor hygiene are the most frequently encountered and clinically significant barriers to wound curing. Injured skin is vulnerable to all type of invasive microbial infection and subsequent development of wound sepsis until complete epithelium is repaired. Bacteria invade wounds directly, causing inflammation and fluid excretion that can interfere with the healing process. Tissue damage and delayed fibroplasia due to bacterial toxins as well as collagen synthesis, topical antimicrobial treatment may be among the most significant method of wound care. The goal of topical antimicrobial treatment in wound care will be to controller microbial colonization and subsequent spread by which wounds can be cured.

PHASES OF THE WOUND HEALING

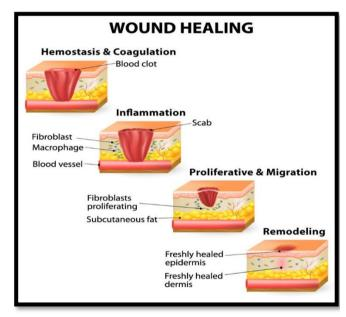

Figure 1: Stages of Wound Healing⁴⁰

1. Inflammatory phase

The effective component of the initiate by the highly inflammation and injury is the preliminary response of the human body. Injury normally results in the restoration of tissue repair purpose. The inflammatory reaction will be divided into vascular and cellular response.

Primary wounding is a method of limited validation, plasma and liquid extravasation into the extravascular capacity and obstructive of lymphatic drainage is make basic symbols of swelling with redness, inflammation and high temperature.

This acute inflammation reaction is frequently 24 to 48 hrs and some cases is persisting upto 2 weeks. The tissue damage may be causes blood vessels distraction and blood loss.

Platelets may be adhering, collective and free various intermediaries to ease clotting. The blood coagulation is the main purpose of the hemostasis and the subordinate but similarly significant role of platelets will be initiating the curing force through release of chemo attractants and growing aspects at the similar time the clot will be given a medium support for the re-equipment of cells to a wounded range in responding to these significant intermediaries will be leukocytes, with neutrophils and macrophages permeate the injured range and support in cleaning and eliminating injured tissue fragments and external elements¹⁸.

2. Proliferative Phase

Early inflammatory responses that may provide to injury the needed outline for manufacture after an innovative functional barricade. The cellular activity will prevail at this stage of treatment. Major events during this phase will create an absorbency barricade (i.e. epithelialization), establishment the suitable body fluid source (i.e., angiogenesis), and purification of the injured subcutaneous muscle (i.e. fibroplasias).

3. Reepithelization phase

Reepithelization after skin injury is a process by which the epidermis can be repaired. In which involved many types of process causing the wound to have epidermal keratinocytes. The proliferation of keratinocytes further extending the epithelial tongue would be used to complement the epithelium to differentiate epithelium into a stratified skin then restore a folded epidermis and underlying dermis¹⁹.

4. Remodeling phase

Remodeling phase is a consist of matrix and subsequent changes over the period. During the process entire wound is repair because primary inflammatory phase in present fibrin clots is exchanged by granulation tissue. Type three collagen and enriches plasma vessels during the proliferative stage. And later the collagenous scar was mainly replaced by the type one collagen with very fewer of matured blood vessels²⁰. A feature of wound transformation is the variation in extracellular matrix arrangement. Collagen fibers comprise about 80% of the dehydrated weight of usual human dermis and major proteins which provides strength and hardness of dermal tissue category one collagen to about 80% collagen in healthy adults and constitutes 10% collagen in type three collagen dermis²¹. Type three collagen granulation tissue is the major collagen produced by fibroblasts. Type tree collagen primary appear later (48 to 72 hours) Maximum secretion between five to seven days. Total volume of collagen during repair quickly increased, Reaches an extreme of two to three weeks later injury²².



WOUND HEALING IN DIABETES

The method of treatment in diabetes is primarily considered by inflammatory conditions, disordered angiogenesis processes, reduction of endothelial progenitor cells and imbalance in the extracellular matrix. As seen in the curing of the wounds in the body, still in diabetes, neutrophils and macrophages were instantly present in the area of infiltrating, a region of wound focused by chemotactic chemokines that was mainly elevated in diabetes²³. In diabetes the production of some growth factors involved in initiating and maintaining the curing process in diabetes may be compromised.

For example- Low level of insulin such as growth factor-1 (IGF-1) and distorted growth factor- β (TGF- β) have been reported in wound tissue in both diabetic animals and humans. IGF-1 was concerned in cell-granulation and wound repithelialization²⁴, whereas TGF β human resources immune cells, keratinocytes, fibroblasts, and vascular cells and is involved in angiogenesis and development of ECM²⁵. However, the balance between diabetes, the development of new vessels, and promoting their maturation had deteriorated.

Angiogenesis causes senescence in endothelial cells, having high glucose level and capillary thickness in the wound area are insufficient. Hyperglycaemia affects HIF-1 α stability and activation and as a result is underlying HIF-1 α target genes such as VEGF²⁶. Additionally, in diabetic animal models, macrophages, which were the main source of VEGF, exhibited impaired phagocytic action and altered phenotypes, resulting in breakdown of tissue repair²⁷. Therefore in db/db mice VEGF-A mRNA and protein levels were extensively reduced compared to manage mice and treatment with VEGF-A caused accelerated wound closing, though this was characterized by early leaky and malformed vasculature and a big local edema very clear until VEGF-A treatment was ceased²⁸.

In this situation, distorted production of both proangiogenic and vascular maturation factors seen in diabetes leads to a reduced residents of endothelial progenitor cells in the bone marrow²⁹, thus leading to an abnormal modifications, in angiogenic sprouts and, in conclusion an aberrant vascular architecture in diabetic lesions³⁰.

Furthermore, the maturation phase of wound healing appeared to be impaired in diabetes. The production of factors caused by the vascular mature phenotype (including angiopoietin (ANG) 1 and 2, PDGF) was compromised³¹ and current application of ANG1 and PDGF increased wound healing in a mouse model of diabetes induced by streptozotocin or in db/db mice respectively^{31,32}.

Finally, pathology in the regulation of ECM, whose buildup was modified by metalloproteinase (MMPs) and tissue inhibitor of metalloproteinase (TIMPs), was observed in diabetes. High MMPs levels were reported in wound, due to high glucose that could directly induce MMPs production and TIMPs insufficiency, thus contributing to disturbing the healing process³³.

MMPs was involved in different stages of wound healing such as cell migration through degraded ECM, leukocyte invasion, processing of various cytokines and growth factors involved in the curing process. A equilibrium between MMPs and TIMPs was necessary to avoid disruption of the scaffolding structures necessary for wound healing³⁴.

Factors affecting the wound healing

Many factors are affected to the wound healing.

a) Age

Many treatments related to changes that are related to age. Studies have shown that wound curing is delaying in people over the age of 60 due to changes that occur with age^{35, 36}.

b) Infection

Fungus and microorganisms are entering the skin due to wound. When infection is present in the surface of wound so these wounds are shaped, this requires antimicrobial drug to cure the wound³⁸.

c) Poor nutrition

Poor diet can be a resource to cure wound in the body. Because infections increase a person Protein and calories need in addition, the wound come out of huge amount of protein daily. When calories become unsatisfactory, the body can breakdown proteins for energy. This will decrease the body's capacity to heal³⁷.

d) Lack of hydration

Lacks of wetness on the surface of a wound inhibit cellular migration. This leads to decreased blood oxidation and delayed wound healing. Dehydration due to the lack of sodium or water will delay all aspects of healing progression.

e) Systemic cause

Common systematic ailments will contain diabetes mellitus and immunodeficiency. Diabetes mellitus plays a huge role in the healing method of wound. It can predict lesion due to reduced excitation and poor arterial flow in patients. It is necessary to manage blood sugar in a diabetic patient to encourage wound healing³⁹.

f) Obesity

Obesity is also at risk for many disease and health related conditions. These include coronary heart disease, type 2 diabetes, cancer, hypertension, respiratory problems, stroke, and impaired wound healing⁴⁰.



Abnormal wound healing

Though a complete conversation of the various situations connected with abnormal wound healing is outside the possibility of this analysis, more than a few examples will explain the multifactorial quality of these situations. Diabetic ulcers are a brilliant example of how many physiologic and biochemical faults can central to reduced healing. They generally occur in patients who are incapable to sense and relieve cutaneous pressure because of neuropathy⁴¹.

Needs of antimicrobial wound healing

The main requirement for antimicrobial wound healing is medication resistant to bacteria⁴². Most chronic wounds for example older patients and diabetic patients with leg and foot ulcers may suffer from complication of unfortunate movement on the lesser boundaries. In addition to tropical dressing can be helpful in avoiding the adverse effects of high dose antibiotic administration (oral and IV). Which may include allergic reaction, insomnia, vomiting, diarrhea, nausea, headache, etc. infectious concentration may be required at the site of infected bone⁴³.

Wound healing through antimicrobial

Antibiotic dressings are non-toxic in nature, and effort successfully on goal site lacking harming the multitude muscles perfect antimicrobial healing must consume spectrum movement in opposition to all major microbes, host cells must be non-allergic and nontoxic. These should also be the ability to eliminate and exhaust and maintain the moist environment of a wound⁴⁴. Medication should be rapidly release uninterruptedly must reduce the risk and cost should be reduced⁴⁵.

1. Polymer based antimicrobial wound healing

Mostly natural and synthetic polymers are used for acute and chronic wound curing due to biodegradable, biocompatible and wound exudate healing capacity. Polymer and antimicrobial drugs will provide effective dressing to progress wound curing⁴⁶. For wound healing new insights into ancient challenge led to the evaluation of hydrogel dressing based on a synthetic polymer that revealed biocompatible and antimicrobial action⁴⁷.

And another study the synthetic polymer alcohol was miscellaneous with calcium alginate and formed Nanofiber matrix by electro spinning methods. According to in-vitro antibacterial test the rate of embarrassment of *S. aureus* depend on the quantity of calcium alginate chitosan is a polymer⁴⁸. Whose positive charges interact with the microbial cell film together with the negative charges definitely in distraction and excitement Carboxymethyl chitosan was described as wide-ranging spectrum antibiofilm agent⁴⁹, which will avoid biofilm creation *E. coli* and *S. aureus* by 81.6 and 74.6 percent correspondingly⁵⁰.

2. Antioxidants

In wound healing, wound sites were attracted by biologically active mediators in the inflammatory phase of neutrophils, leukocytes, and monocytes, and through phagocytosis, microorganisms and foreign debris were attacked, which also lead to the manufacture of ROS⁵¹. The antioxidant system in the cell was developed to play a vital role in redox homeostasis or scouring these free radicals to maintain a balance between free radical and antioxidant⁵². ROS, including superoxide (O2-), hydrogenperoxide (H2O2), hydroxylhydricle and other reactive oxygen derivatives, were very lethal, which have also caused extensive damage to proteins, DNA, and lipids, there by affecting usual cellular performance⁵³. ROS were produced as an unavoidable by-product of oxidative phosphorylation in the cell⁵⁴. ROS were constantly generated at basal levels. However, they were not capable to cause harm, as they were being scavenged by the antioxidant mechanism⁵⁵. High levels of ROS could break cells by oxidizing lipids and proteins, with levels strongly controlled by the presence of ROS scavenging enzymes and small molecule antioxidants⁵⁶. Altered redox signalling (non-balance between free radicals and antioxidants) that leads to oxidative stress was broadly accepted as a provider to the development of diabetes complications, including cardiac disease, nephropathy, and retinopathy^{57,58}. The build up of ROS lead to the damage of the canteen of endogenous stem cells, growth factors, and nucleic acids in the wound tissue, thus significantly harming their regenerative ability, thereby delaying wound healing⁵⁹.

3. Phenytoin

Gingival fibrous overgrowth is caused by Phenytoin. Phenytoin is use as an anticonvulsant drug found in about 50% of treated patients⁶⁰.

The Phenytoin drug increased the proliferation of fibroblast proliferation during the release of cytokines of keratinocytes, not other cell types in- vitro^{61,62}.

Phenytoin stimulates the development of granulation tissue, reduce collagen, and promote collagen invention and deposition, growing the strength of the injured area⁶³.

Phenytoin also showed the ability to increase VGF and FGF at the wound site, resulting in the stimulation of new vessel formation⁶⁴.

Accordingly, biopsies of lesion tissue treated with phenytoin exhibited increased collagenisation, signs of neovascularisation and reduced the infiltration of circulating inflammatory cells.

A topical formulation of phenytoin was then formulated and proved to be efficacious in accelerating wound healing in trophic leprosy⁶⁵ ulcers and in melanocytic navi surgery. Following several other studies, either placebo or other comparators, random or not, but most of them shared a poor description of the study details. A systematic reconsider had underscored this restriction, importance the poor working quality of the available studies, though,



a large range of concentration used without signal seemed to point out topical phenytoin of a specific effect in wound healing⁶⁰.

4. Metformin

Biguanide metformin is known worldwide as a drug for the treatment of type II DM^{66} .

Metformin is exposed to also modulate other pathway of inflammation such as nuclear factor kappa B (NF-kB) and mitogen-activated protein kinase (MAPK)/c-Jun NH2-terminal kinase (JNK). All this confirmed that immune modulators and anti-inflammatory properties may support the possible of metformin for the treatment of wound healing. Activation of AMPK though inhibition of mTOR and NOD-like receptor protein 3 (NLRP3) inflammasome was in fact able to modulate polarization of macrophages near the M2 phenotype, all effects that come together towards the resolution of wound closure⁶⁷.

Accordingly, topically applied metformin in a pluronic gel formulation accelerated healing of excisional wounds in rat skin with a parallel increased polarization of M2 macrophages through activation of AMPK and ensuing downregulation of the mTOR/NLRP3 inflammasome signaling pathway⁶⁸.

Quicker wound healing and improved angiogenesis have been observed in db/db diabetic rats following systemic administration of metformin for 14 days⁶⁹. These effects have been simultaneous with increased function of endothelial precursor cells and nitric oxide (NO) levels as well as antioxidant activity. Metformin is also able to repair basal levels of thrombospondin 1, an endogenous antiangiogenic mediator known to be involved in vascular complications in diabetes⁶⁹.

The clinical response observed have been attributed to increased manufacture of TGF β in the wounded area, a growth factor known to affect angiogenesis, inflammatory reaction, granulation tissue development, ECM deposition, re-epithelization and remodeling, thus promoting the healing process⁷⁰.

More recently, metformin was also tested in combination with non-pharmacological approaches such as photobiomodulation for the effect on wound healing in DM type 2 rats. Interestingly, systemic organization of metformin and photobiomodulation showed a synergistic impact on skin restore by increasing fibroblasts, with improved formation of granulation tissue, by inducing new blood vessels and by modulate the inflammation and proliferation steps of wound healing⁷¹.

CONCLUSION

Wound healing can be successfully achieved by several phenomena that go on simultaneously in body. The timely, optimal co-working of many diverse structural and cellular elements leads to recovery of tissues. The reparative process is a big process and takes lot of energy and synchronization. The diabetic patients need to take care of the management of their glucose levels for easy and rapid recovery of the wounds. This will also help in easy recovery and acute wounds can be treated well before they are converted to chronic wounds.

REFERENCES

- Boateng JS, Matthews KH, Stevens HN, Eccleston GM. Wound healing dressings and drug delivery systems: a review. J Pharm Sci. 2008; 97 (8):2892–2923. DOI: <u>10.1002/jps.21210</u>
- Flanagan M. Wound care. Assessment criteria. Nurs Times. 1994;90(35):76–88.
- 3. Hutchinson J. The Wound Programme. Centre for Medical Education: Dundee; 1992.
- Singer AJ, Clark RA. 1999. Cutaneous wound healing. N Engl J Med. 1999; 341:738–746. DOI: <u>10.1056/NEJM199909023411006</u>
- Gottrup F, Melling A, Hollander DA. An overview of surgical site infections: aetiology, incidence and risk factors. EWMA J. 2005;5(2):11–15.
- Alavi A, Sibbald RG, Phillips TJ, Miller OF, Margolis DJ, Marston W, Woo K, Romanelli M, Kirsner RS. What's new: management of venous leg ulcers: approach to venous leg ulcers. J Am Acad Dermatol. 2016;74(4):627–640. DOI: <u>10.1016/j.jaad.2014.10.048</u>
- S. P. Pendsey, "Understanding diabetic foot," International Journal of Diabetes in Developing Countries, vol. 30, no. 2, pp. 75–79,2010. <u>10.4103/0973-3930.62596</u>
- N. Singh, D. G. Armstrong, and B. A. Lipsky, "Preventing foot ulcers in patients with diabetes," Journal of the American MedicalAssociation,vol.293,no.2, 2005 pp.217–228, DOI: <u>10.1001/jama.293.2.217</u>
- 9. xdAbu-Al-Basal MA. Healing potential of Rosmarinus officinalis L. on fullthickness excision cutaneous wounds in alloxan-induced-diabetic BALB/c mice. J Ethnopharmacol2010;131:443e50. DOI: 10.1016/j.jep.2010.07.007
- Lerman OZ, Galiano RD, Armour M, Levine JP, Gurtner GC. Cellular dysfunction in the diabetic fibroblast: impairment in migration, vascular endothelial growth factor production, and response to hypoxia. Am J Pathol 2003;162: 303e12.
- Sivan-Loukianova E, Awad OA, Stepanovic V, Bickenbach J, Schatteman GC. CD34b blood cells accelerate vascularization and healing of diabetic mouse skin wounds. J Vasc Res 2003;40:368e77.
- 12. Hirsch T, Spielmann M, Zuhaili B, Koehler T, Fossum M, Steinau HU, et al. Enhanced susceptibility to infections in a diabetic wound healing model. BMC Surg 2008;8:5.
- Abu-Al-Basal MA. In vitro and in vivo anti-microbial effects of Nigella sativa Linn. Seed extracts against clinical isolates from skin wound infections. Am J Appl Sci 2009;6:1440e7.
 DOI: https://doi.org/10.3844/ajassp.2009.1440.1447
- Li WL, Zheng HC, Bukuru J, De Kimpe N. Natural medicines used in the traditional Chinese medical system for therapy of diabetes mellitus. J Ethnopharmacol2004;92:1e21._DOI: <u>10.1016/j.jep.2003.12.031</u>



- Kumar B, Vijayakumar M, Govindarajan R, Pushpangadan P. Ethnopharmacological approaches to wound healing e exploring medicinal plants of India. J Ethnopharmacol2007;114:103e13
- Cotran, RS, Abbas AK, Fausto N, Robbins SL, Kumar V. Robbins &Cotran: Patologia - Bases Patológicas das Doenças. 7. ed. Rio de Janeiro: Elsevier, 2005.1592 p.
- 17. Nayak BS, Sandiford S, Maxwell A. Evaluation of wound healing of ethanolic extract of Morindacetrifolia L leaf. Evid Based Complement Alternat Med. 2009;6:351-6.
- 18. Kirsner RS, Eaglstein WH. The wound healing process. Dermatol Clin 1993;11:629-40.
- Hell E, Lawrence JC. The initiation of epidermal wound healing in cuts and burns. Br J Exp Pathol 1979;60:171-9. PMID: <u>444419</u>
- Welch MP, Odland GF, Clark RA. Temporal relationships of F-actin bundle formation, collagen and fibronectin matrix assembly, and fibronectin receptor expression to wound contraction. J Cell Biol 1990;110:133-45.__DOI: 10.1083/jcb.110.1.133
- Booth BA, Polak KL, Uitto J. Collagen biosynthesis by human skin fibroblasts: I. Optimization of the culture conditions for synthesis of type I and type III procollagens. Biochim Biophys Acta 1980;607: 145-60.DOI: <u>10.1016/0005-2795(80)90095-</u> <u>1</u>
- Abercrombie M, Flint MH, James DW. Wound contraction in relation to collagen formation in scorbutic guinea pigs. J Embryol Exp Morph 1956;4:167-75.
- Wetzler,C.;Kampfer,H.;Stallmeyer,B.;Pfeilschifter,J.;Frank,S. Largeandsustainedinductionofchemokines during impaired wound healing in the genetically diabetic mouse: Prolonged persistence of neutrophils and macrophages during the late phase of repair. J. Invest. Dermatol. 2000;115:245–253. DOI: <u>10.1046/j.1523-1747.2000.00029.x</u>
- Brown, D.L.; Kane, C.D.; Chernausek, S.D.; Greenhalgh, D.G. Differential expression and localization of insulin-like growth factors I and II in cutaneous wounds of diabetic and nondiabetic mice. Am. J. Pathol. 1997;151:715–724.
- Roberts, A.B. Transforming growth factor-beta: Activity and efficacy in animal models of wound healing. Wound Repair Regen. 1995;3:408–418. <u>doi.org/10.1006/clin.1996.4308</u>
- Semenza, G.L. HIF-1: Mediator of physiological and pathophysiological responses to hypoxia. J. Appl. Physiol. 2000;88:1474–1480.
- Khanna,S.;Biswas,S.;Shang,Y.;Collard,E.;Azad,A.;Kauh,C.;Bh asker,V.;Gordillo,G.M.;Sen,C.K.;Roy,S. Macrophage dysfunction impairs resolution of inflammation in the wounds of diabetic mice. PLoS ONE 2010;5:e9539.
- Galiano, R.D.; Tepper, O.M.; Pelo, C.R.; Bhatt, K.A.; Callaghan, M.; Bastidas, N.; Bunting, S.; Steinmetz, H.G.; Gurtner, G.C. Topical vascular endothelial growth factor accelerates diabetic wound healing through increased angiogenesis and by mobilizing and recruiting bone marrowderived cells. Am. J. Pathol. 2004;164:1935–1947.
- 29. Drela, E.; Stankowska, K.; Kulwas, A.; Rosc, D. Endothelial progenitor cells in diabetic foot syndrome. Adv. Clin. Exp. Med. Off. Organ Wroc. Med. Univ. 2012;21:249–254.

- Sangiorgi,S.;Manelli,A.;Reguzzoni,M.;Ronga,M.;Protasoni,M .;Dell'Orbo,C.Thecutaneousmicrovascular architecture of human diabetic toe studied by corrosion casting and scanning electron microscopy analysis. Anat. Record 2010;293:1639–1645. <u>https://doi.org/10.1002/ar.21168</u>
- 31. Beer, H.D.; Longaker, M.T.; Werner, S. Reduced expression of PDGF and PDGF receptors during impaired wound healing. J. Investig. Dermatol. 1997;109:132–138.
- Balaji, S.; Han, N.; Moles, C.; Shaaban, A.F.; Bollyky, P.L.; Crombleholme, T.M.; Keswani, S.G. Angiopoietin-1 improves endothelial progenitor cell-dependent neovascularization in diabetic wounds. Surgery 2015;158:846–856
- Lobmann, R.; Zemlin, C.; Motzkau, M.; Reschke, K.; Lehnert, H. Expression of matrix metalloproteinases and growth factors in diabetic foot wounds treated with a protease absorbent dressing. J. Diabetes Complicat. 2006;20:329– 335.
- Liu, Y.; Min, D.; Bolton, T.; Nubé, V.; Twigg, S.M.; Yue, D.K.; McLennan, S.V. Increased matrix metalloproteinase-9 predicts poor wound healing in diabetic foot ulcers. Diabetes Care 2009;32:117–119.
- 35. Gosain A, DiPietro LA, Aging and wound healing. World J Surg 2004;28:321-326.
- Keylock KT, Vieira VJ, Wallig MA, DiPietro LA, Schrementi M, Woods JA. Exercise accelerates cutaneous wound healing and decreases wound inflammation in aged mice. Am J Physiol Regul Integr Comp Physiol 2008;294:R179-R184.
- 37. Arnold M, Barbul A. Nutrition and wound healing. Plast Reconstr Surg 2006;117(7 Suppl):42S-58S.
- 38. Edwards R, Harding KG. Bacteria and wound healing. Curr Opin Infect Dis 2004;17:91-96.
- Rodriguez PG, Felix FN, Woodley DT, Shim EK. The role of oxygen in wound healing: a review of the literature. Dermatol Surg 2008;34:1159-1169.
- 40. Wilson JA, Clark JJ. Obesity: impediment to postsurgical wound healing. Adv Skin Wound Care 2004;17:426-435.
- 41. Nolan CM, Beaty HN, Bagdade JD. Further characterization of the impaired bactericidal function of granulocytes in patients with poorly controlled diabetes. Diabetes 1978;27:889-94.
- Zubair M, Malik A, Ahmad J. Clinico-microbiological study and antimicrobial drug resistance profile of diabetic foot infections in North India. Foot (Edinburgh, Scotland). 2011;21(1):6–14.
- 43. Gethin G. Role of topical antimicrobials in wound management. J Wound Care. 2009;Nov:4–8.
- Moura LI, Dias AM, Carvalho E, de Sousa HC. Recent advances on the development of wound dressings for diabetic foot ulcer treatment—a review. Acta Biomater. 2013;9(7):7093–7114.
- Harding KG, Jones V, Price P. Topical treatment: which dressing to choose. Diabetes Metab Res Rev. 2000;16: S47– S50.
- 46. Mogosanu GD, Grumezescu AM. Natural and synthetic polymers for wounds and burns dressing. Int J Pharm. 2014;463(2):127–136.



Available online at www.globalresearchonline.net

©Copyright protected. Unauthorised republication, reproduction, distribution, dissemination and copying of this document in whole or in part is strictly prohibited.

- Biazar E, Roveimiab Z, Shahhosseini G, Khataminezhad M, Zafari M, Majdi A. Biocompatibility evaluation of a new hydrogel dressing based on polyvinylpyrrolidone/ polyethylene glycol. J Biomed Biotechnol. 2012; Article ID 343989.
- Tarun K, Gobi N. Calcium alginate/PVA blended nano fibre matrix for wound dressing. Indian J Fibre Textile Res. 2012;37(2):127–132.
- 49. Dai T, Tanaka M, Huang YY, Hamblin MR. Chitosan preparations for wounds and burns: antimicrobial and wound-healing effects. Exp Rev Anti-infect Ther. 2011;9(7): 857–879.
- Tan Y, Han F, Ma S, Yu W. Carboxymethyl chitosan prevents formation of broadspectrum biofilm. Carbohydr Polym. 2011;84(4):1365–1370.
- He, J.; Liang, Y.; Shi, M.; Guo, B. Anti-oxidant electroactive and antibacterial nanofibrous wound dressings based on poly (ε-caprolactone)/quaternized chitosan-graftpolyaniline for full-thickness skin wound healing. Chem. Eng. J. 2020;385:123464.
- 52. Tauler Riera, P. Redox Status. In Encyclopedia of Exercise Medicine in Health and Disease; Mooren, F.C., Ed.; Springer: Berlin/Heidelberg, Germany, 2012; pp. 751–753.
- Apel, K.; Hirt, H. Reactive oxygen species: Metabolism, oxidative stress, and signal transduction. Annu. Rev. Plant Biol. 2004:55:373–399.
- Liemburg-Apers, D.C.; Willems, P.H.; Koopman, W.J.; Grefte, S. Interactions between mitochondrial reactive oxygen species and cellular glucose metabolism. Arch. Toxicol. 2015:89:1209–1226.
- 55. Das, K.; Roychoudhury, A. Reactive oxygen species (ROS) and response of antioxidants as ROS-scavengers during environmental stress in plants. Front. Environ. Sci. 2014;2:53.
- Birben, E.; Sahiner, U.M.; Sackesen, C.; Erzurum, S.; Kalayci, O. Oxidative stress and antioxidant defense. World Allergy Organ. J. 2012;5:9–19
- 57. Montezano, A.C.; Dulak-Lis, M.; Tsiropoulou, S.; Harvey, A.; Briones, A.M.; Touyz, R.M. Oxidative stress and human hypertension: Vascular mechanisms, biomarkers, and novel therapies. Can. J. Cardiol. 2015;31:631–641.
- Giacco, F.; Brownlee, M.; Schmidt Ann, M. Oxidative Stress and Diabetic Complications. Circ. Res. 2010;107:1058–1070.
- 59. Wu, H.; Li, F.; Shao, W.; Gao, J.; Ling, D. Promoting Angiogenesis in Oxidative Diabetic Wound

Microenvironment Using a Nanozyme-Reinforced Self-Protecting Hydrogel. ACS Cent. Sci. 2019;5:477–485.

- Keppel Hesselink, J.M. Phenytoin repositioned in wound healing: Clinical experience spanning 60 years. Drug Discov. Today. 2018;23:402–408.
- Moy, L.S.; Tan, E.M.; Holness, R.; Uitto, J. Phenytoin modulates connective tissue metabolism and cell proliferation in human skin fibroblast cultures. Arch. Dermatol. 1985;12:79–83. [CrossRef]
- 62. Bhatia, A.; Prakash, S. Topical phenytoin for wound healing. Dermatol. Online J. 2004;10:5.
- 63. Patil, M.M.; Sahoo, J.; Kamalanathan, S.; Pillai, V. Phenytoin Induced Osteopathy-Too Common to be Neglected. J. Clin. Diagn. Res. 2015;9:OD11.
- 64. Pereira, C.A.; Alchorne Ade, O. Assessment of the effect of phenytoin on cutaneous healing from excision of melanocytic nevi on the face and on the back. BMC Dermatol. 2010;10:7.
- Bansal, N.K. Comparison of topical phenytoin with normal saline in the treatment of chronic trophic ulcers in leprosy. Int. J. Dermatol. 1993;32:210–213. [CrossRef] [PubMed]
- 66. Rena, G.;Hardie, D.G.;Pearson, E.R.The mechanisms of action of metformin. Diabetologia 2017;60:1577–1585.
- Wang, T.; Zhao, J.; Zhang, J.; Mei, J.; Shao, M.; Pan, Y.; Yang, W.; Jiang, Y.; Liu, F.; Jia, W. Heparan sulfate inhibits inflammation and improves wound healing by downregulating the NLR family pyrin domain containing 3 (NLRP3) inflammasome in diabetic rats. J. Diabetes 2018;10:556–563
- Qing, L.; Fu, J.; Wu, P.; Zhou, Z.; Yu, F.; Tang, J. Metformin induces the M2 macrophage polarization to accelerate the wound healing via regulating AMPK/mTOR/NLRP3 inflammasome singling pathway. Am. J. Transl. Res. 2019;11:655–668.
- Han, X.; Tao, Y.; Deng, Y.; Yu, J.; Sun, Y.; Jiang, G. Metformin accelerates wound healing in type 2 diabetic db/db mice. Mol. Med. Rep. 2017;16:88691–8698.
- El Gazaerly, H.; Elbardisey, D.M.; Eltokhy, H.M.; Teaama, D. Effect of transforming growth factor Beta 1 on wound healing in induced diabetic rats. Int. J. Health Sci. 2013;7:160–172.
- Bagheri, M.; Mostafavinia, A.; Abdollahifar, M.A.; Amini, A.; Ghoreishi, S.K.; Chien, S.; Hamblin, M.R.; Bayat, S.; Bayat, M.Combined effects of metformin and photobiomodulation improve the proliferation phase of wound healing in type 2 diabetic rats. Biomed. Pharmacother. 2020;123:109776.

Source of Support: None declared.

Conflict of Interest: None declared.

For any question relates to this article, please reach us at: editor@globalresearchonline.net New manuscripts for publication can be submitted at: submit@globalresearchonline.net and submit_ijpsrr@rediffmail.com



International Journal of Pharmaceutical Sciences Review and Research